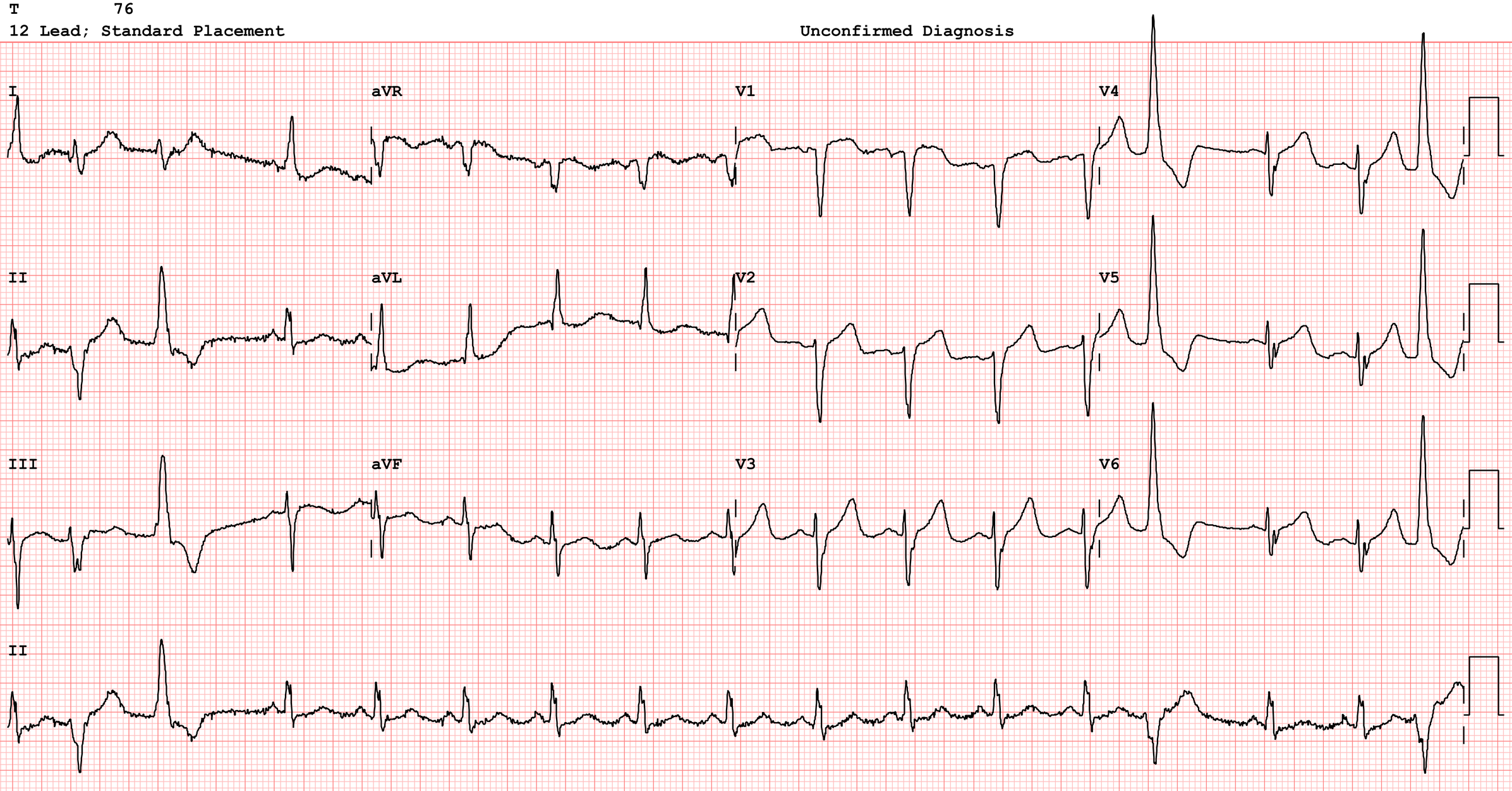
THOGITI PRAMESHWARAMMA 29/05/2021 09:59:26

65 Years Female SRINIVASA HEART CENTRE,HNK,WGL.

Rate	98	. SINUS TACHYCARDIA.....rate> 99
RR	612	. PAIRED VENTRICULAR PREMATURE COMPLEXES.....sequence of 2 V complexes
PR	53	. SHORT PR INTERVAL.....PR <110mS
QRSD	111	. INCOMPLETE LEFT BUNDLE BRANCH BLOCK.....QRSd>110mS, terminal axis(-90,-1)
QT	380	. ST ELEVATION, CONSIDER ANTEROLATERAL INJURY.....ST >0.15mV, I aVL V2-V6
QTcB	486	. BORDERLINE PROLONGED QT INTERVAL.....QTc >485mS
QTcF	448	
--AXIS--		
P	102	
QRS	-6	
T	76	

- ABNORMAL ECG -

12 Lead; Standard Placement Unconfirmed Diagnosis



Device: Speed: 25 mm/sec Limb: 10 mm/mV Chest: 10.0 mm/mV F 60~ 0.15-150 Hz 100B CL P?